



Case Report

ISSN : 2277-3657
CODEN(USA) : IJPRPM

Methyl-Prednisolone and Betamethasone Induced Iatrogenic Cushing Syndrome - A Rare Case Report

Faaiz Khan¹, Jumana Hakeem¹, Mitta Raghavendra^{1*}, Sushanta Kumar Das², Vallala Venakata Rajesham³, Tadikonda Rama Rao⁴

¹Department of Pharm. D, CMR College of Pharmacy, Medchal road, Kandlakoya (V), Hyderabad, Telangana-501401, India.

²Department of Pharmacy Practice, Mata Gujri College of Pharmacy, (Mata Gujri University), Kishanganj, Bihar- 855107, India.

³Department of Pharmacology, CMR College of Pharmacy, Medchal road, Kandlakoya (V), Hyderabad, Telangana-501401, India.

⁴Department of Pharmaceutics, CMR College of Pharmacy, Medchal road, Kandlakoya (V), Hyderabad, Telangana-501401, India.

*Email: mittargv@gmail.com

ABSTRACT

Effects of supraphysiologic Glucocorticoid levels originating from exogenous administration of Glucocorticoids known as iatrogenic Cushing syndrome and endogenous overproduction by the adrenal gland (ACTH dependent) or by abnormal adrenocortical tissues (ACTH independent) known as ectopic Cushing syndrome. We report a case of a 50-year-old male patient with symptoms of abdominal distension, swelling of the face, fat deposition around the neck, buffalo hump, and loss of muscles in the upper limbs. The patient had a history of administration of Betamethasone 0.5mg for about 6 months and Methylprednisolone 16mg OD for 15 days. The patient was diagnosed with iatrogenic Cushing syndrome. The steroid dose was tapered gradually to bring back the adrenal function to a normal position. The co-morbid condition leads to the overall worsening of health condition. Therefore, strict control of the co-morbid condition must be a priority. Similar management strategies were adopted by slowly tapering the dose of steroids weekly along with the addition of Furosemide and Metformin to the treatment regimen to control the underlying co-morbid conditions. The case was well managed with appropriate guidelines followed by medication. Identification and diagnosis of this kind of clinical condition are not always clear and consistent. Hence, awareness of diverse forms of presentation of this disorder should be encouraged. Clinical pharmacists have to be aware of these rare syndromes and support the clinicians in whatever ability is required. Far outreach to all healthcare professionals in the form of such case studies can also be an additional tool to create awareness.

Key words: Adrenocorticotrophic hormone, Glucocorticoids, Methylprednisolone, Betamethasone

INTRODUCTION

Cushing syndrome is caused by excessive activation of glucocorticoid receptors. The iatrogenic (exogenous) is the most frequent Cushing syndrome which is caused due to the prolonged administration of synthetic glucocorticoids such as prednisolone. The endogenous Cushing syndrome is uncommon and is due to the overproduction of cortisol by adrenal glands because of an adrenal tumor, excessive production of ACTH by a pituitary tumor, or ectopic ACTH production by other tumors [1]. Iatrogenic Cushing syndrome (ICS) is presented with weight gain usually central obesity with redistribution of fat to truncal areas and the appearance of

dorsocervical and supraclavicular fat pads (buffalo hump) and the classic moon face. Osteoporosis, plethora, easy bruising, thin skin, abdominal striae, myopathy, and muscle weakness can also be seen. The psychological adverse effects include depression and psychosis. Patients are also susceptible to poor wound healing which increases the incidence of infections and atherosclerotic disease [2]. In healthy individuals, the pituitary gland secretes the ACTH that stimulates the adrenal glands to secrete cortisol. When the steroids are administered, suppression of this hypothalamic pituitary adrenal axis occurs [3]. Steroids induce gluconeogenesis and inhibit the uptake of glucose by the cells which results in hyperglycemia and hypertension. The catabolic effects cause loss of collagen and reabsorption resulting in the development of osteoporosis and increased susceptibility to fractures. Patients with Cushing syndrome are at risk of various infections because glucocorticoid suppresses the immune system [4]. Certain features such as an increase in intraocular pressure, cataracts, benign intracranial hypertension, osteoporosis, and pancreatitis are more common in the ICS than in the exogenous Cushing syndrome [5]. The diagnosis of iatrogenic Cushing syndrome can be made by measuring 24-hour urinary free cortisol or serum cortisol or administration of 1mg Dexamethasone or late-night salivary cortisol and also by checking the past medical history of the patient for administration of steroids in any form [6]. Here, we report a case of a 50-year-old male with iatrogenic Cushing syndrome due to the administration of Tab. Methylprednisolone and Tab. Betamethasone.

Case presentation

A 50-year-old male patient was admitted to the department of general medicine on 24/12/20 with complaints of abdominal distension for 2 months, swelling of the face for 2 months, and shortness of breath (SOB) for 2 months (grade 1). On clinical examination, his vitals were found to be 150/90 mm of Hg and increased blood sugar levels of 193 mg/dl. He also had fat deposition around the neck (increased supraclavicular fat) and buffalo hump. The patient also presented with a loss of muscle mass in the upper and lower limbs. An X-ray of the pelvic region showed decreased bone density which indicated osteoporosis. The patient's past medical history reveals pain in the abdominal region and SOB after intake of alcohol. His past medication history revealed the usage of Tab. Betamethasone 0.5mg for about 6 months and Tab. Methyl-prednisolone 16mg OD for about 15 days. His day-wise progress and prescription are shown in **Table 1**. The endocrinologist report is listed in **Table 2**. Moreover, the patient underwent various diagnostic tests during the hospital stay which are listed in **Table 3**.

Table 1. Day-wise progress and prescription

| Day | Drugs and formulation | Dose and schedule |
|--|---|---|
| | Upon admission, he was prescribed with | |
| Day 1 22/12/2020 Admission | Tab. Prednisolone Tab. Fludrocortisone Tab. Ranitidine Albumin powder Tab. Furosemide Tab. Metformin | 5mg - 0 - 2.5 mg 0.1mg OD 150mg OD 1 spoon in 100ml milk 20mg OD |
| | He was also advised bed rest and high protein diet | |
| Day 2 23/12/2020 Complaints of abdominal distension and facial puffiness | Along with the previous day's prescription following medications were added Tab. Multivitamin Tab. Calcium and vitamin D3 Tab. Vitamin C Stop Tab. Fludrocortisone | P/O OD P/O OD P/O OD |
| Day 3 - 7 24/12/2020 -28/12/2020 | No fresh complaints. The same treatment was continued | |
| Day 8 29/12/2020 discharged | Tab. hydrocortisone Tab. Theophylline Tab. calcium and vitamin D3 Tab. Multivitamin Salmeterol inhaler | 15mg – 0 -5 mg for 1 week 12.5 mg – 0 - 5 mg for 1 week 10mg -0 – 5 mg for 1 week 10mg- 0- 2.5 mg for 1 week 7.5 mg -0- 2.5 mg for 1 week 400mg OD P/O OD P/O OD 2 puffs BD |

| | |
|-----------------|----------|
| Tab. Furosemide | 20mg OD |
| Tab. Metformin | 500mg OD |

Table 2. Endocrinologist report

| Clinical parameters | Outcome |
|-----------------------|------------------------------|
| Moon face | Positive (Figure 1) |
| Dorsocervical fat pad | Positive (Figure 2) |
| Facial plethora | absent |
| Lipomastia | Positive (Figure 3) |
| Thin limbs | positive |
| Abdominal striae | absent |
| Cataract | positive |



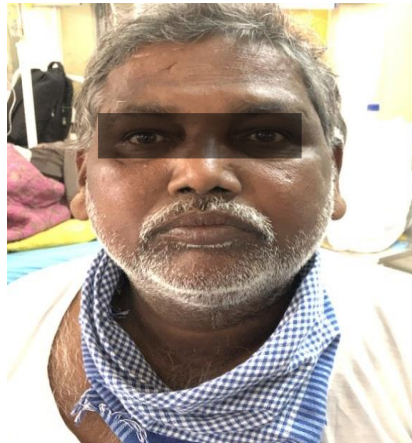

Figure 1. Image of the patient depicting the moon face



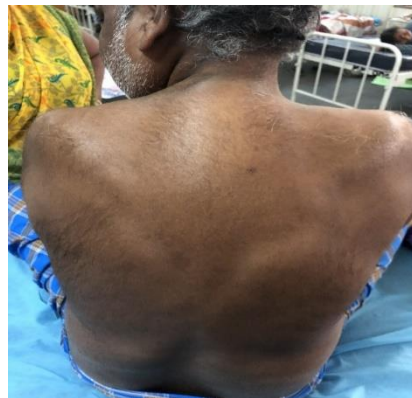

Figure 2. Image of the patient's Dorsocervical fat pad (Buffalo's Hump)



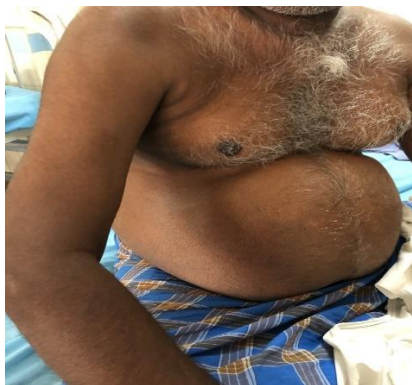

Figure 1. An Image of the patient chest region depicting lipomastia and central obesity

Table 3. Laboratory tests and diagnostic test results during the hospital stay

| Date | Tests | Result | Reference range |
|------------|----------------------------|--|-------------------------------|
| 23/12/2020 | White blood cells | 13.82 | 4-11 × 10 ⁹ /L |
| | Neutrophils | 77% | 50-70% |
| | Lymphocytes | 14.2% | 20-40% |
| | Monocytes | 8.4% | 3-12% |
| | Eosinophils | 0.4% | 0.5-5% |
| | Basophils | 0.00% | 0-0.1% |
| | IMG | 0.60 | 0-999.99 |
| | RBC | 3.07 | 3.5-5.5 × 10 ¹² /L |
| | Hb | 10.1 | 11-16 g/dL |
| | MCV | 97.7 | 80-100fL |
| 23/12/2020 | HCT | 30% | 37-54 |
| | MCH | 33 | 27-34 |
| | Platelets | 197 | 150-450 × 10 ⁹ /L |
| | pH | 7.365 | 7.350-7.450 |
| | PCO2 | 50.8 | 32-45 mm Hg |
| 23/12/2020 | PO2 | 54.8 | 83-108 |
| | HCO3 | 28.3 | 22- 28 mEq/L |
| 23/12/2020 | USG Abdomen | Grade II fatty liver | |
| | ECG | Normal | |
| | Chest X-ray | Normal | |
| 25/12/2020 | Serum cortisol (morning) | 41.26 | 185 – 624 nmol/L |
| | Blood Urea | 20.98 | 15-40mg/dL |
| | Serum cholesterol | 299.1 | < 200mg/dL |
| | Serum creatinine | 0.36 | 0.6-1.2 mg/dL |
| | Triglycerides | 294.2 | < 150mg/dL |
| | HDL | 64.5 | > 55mg/dL |
| | LDL | 175 | < 130mg/dL |
| | VLDL | 58 | 2-30 mg/dL |
| | Direct Bilirubin | 0.10 | 0.3mg/dL |
| | Total serum Bilirubin | 0.83 | 1.2mg/dL |
| 26/12/2020 | Albumin | 3.68 | 3.4-5.4g/dL |
| | ALP | 84.1 | 44-147IU/L |
| | Serum electrolytes | | |
| | Na | 141 | 135-150 mEq/L |
| | K | 4.1 | 3.5-5.0 mEq/L |
| | Cl | 105 | 96-106 mEq/L |
| | CT scan of the abdomen | No abnormalities | |
| | X-Ray of the pelvic region | Decreased bone density (Figure 4) | |

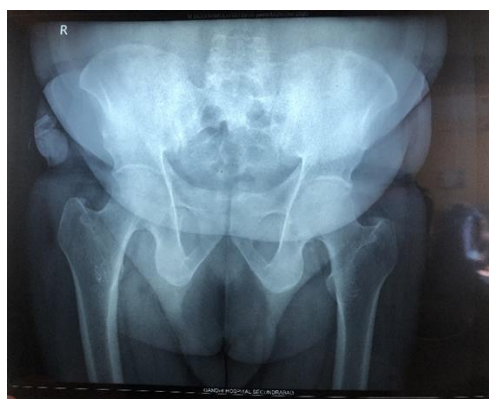

**Figure 4.** X-ray report of the patient's hip region showing a loss in bone density indicating osteoporosis.

RESULTS AND DISCUSSION

Generally, 1% of the general population are long-term users of high doses of corticosteroids for the treatment of various diseases which may lead to the development of iatrogenic Cushing syndrome [4]. In this case, the patient had clinical features such as moon face, buffalo hump, and fat deposition in the neck region, central obesity, thinning of limbs as positive clinical features of iatrogenic Cushing syndrome. The estimation of serum cortisol has confirmed the diagnosis. The patient also had underlying co-morbid conditions such as hypertension and hyperglycemia. In the normal subject, the plasma cortisol levels are at their highest in the morning and lowest at midnight [7]. The same was performed in this case by obtaining the saliva sample at morning 6.30 am. The circadian rhythm is lost in patients with Cushing syndrome as the plasma cortisol level was 42 nmol/L in this patient. A careful clinical examination and related laboratory test help to diagnose iatrogenic Cushing syndrome, a similar approach was adopted in this case to establish the diagnosis. Glucocorticoids affect the bone which leads to the inhibition of bone formation and enhancing bone resorption. The loss of bone mass due to Cushing syndrome can be recovered after the normalization of cortisol levels [8]. The X-ray findings of the patient's pelvic region showed decreased bone density indicating osteoporosis. Furthermore, the ectopic causes of Cushing syndrome in this patient were ruled out by taking a computed tomography scan (CT scan) of the adrenal region which was normal. It was therefore concluded that it is a case of iatrogenic Cushing syndrome only.

To deal with this condition, steroid doses must be tapered gradually to bring back the adrenal function to normal as it gets suppressed due to chronic steroids [9, 10]. Therefore, it requires several months to recover. The co-morbid condition leads to worsening of overall health condition in patients with iatrogenic Cushing syndrome. Therefore, strict control of the co-morbid condition must be a priority in such cases as normalization of co-morbidities may not occur quickly after the Cortisol levels are reduced [11]. Consequently, steroids must be tapered slowly as sudden stoppage may lead to an adrenal crisis. Similar management strategies were adopted in this case by slowly tapering the dose weekly along with the addition of Furosemide and Metformin to the treatment regimen to control the underlying co-morbid conditions [12].

CONCLUSION

Chronic steroid usage may lead to the development of iatrogenic Cushing syndrome which is characterized by central obesity with redistribution of fat to truncal areas, dorsocervical and supraclavicular fat pads (buffalo hump), and classic moon face. A similar condition was identified in this case and was also diagnosed as ICS. The case was well managed with appropriate guidelines followed by medication. Identification and diagnosis of this kind of clinical condition are not always clear and consistent. Hence, awareness of diverse forms of presentation of this disorder should be encouraged. Clinical pharmacists have to be aware of these rare syndromes and support the clinicians in whatever ability is required. Far outreach to all healthcare professionals in the form of such case studies can also be an additional tool to create awareness.

ACKNOWLEDGMENTS : We wholeheartedly convey our sincere regards to the entire medical and non-medical staff of the Department of General Medicine, Gandhi Hospital, Secunderabad, Telangana state who has helped us during the entire period of case collection and discussion.

CONFLICT OF INTEREST : None

FINANCIAL SUPPORT : None

ETHICS STATEMENT : None

REFERENCES

1. Ralston SH, Penman ID, Strachan JW, Hobson R. Davidson's Principles and Practice of Medicine. 23rd ed. London, England: Elsevier Health Sciences; 2018. pp.773-7.
2. Hopkins RL, Leinung MC. Exogenous Cushing's syndrome and Glucocorticoid withdrawal. *Endocrinol Metab Clin N Am.* 2005;34(2):371-84.
3. Alkhuder L, Mawlawi H. Hindawi case reports in Paediatrics. 2019; Article ID 2652961: 1-4.
4. Nandyala V, Prasad KT. Iatrogenic Cushing's syndrome in admitted patients to a rural-based medical college hospital. *Int J Contemp Med Res.* 2017;4(1):17-20.

5. Steward PM, Krone NP. The Adrenal Cortex. In: Melmed S, Polonsky KS, Larsen PR, Kronenberg HM. Williams Textbook of Endocrinology. 12th ed. Philadelphia. Elsevier Saunders; 2011. pp.479-544.
6. Neiman KL. Recent updates on the diagnosis and management of Cushing syndrome. *Endocrinol Meab.* 2018;33(2):139-46.
7. Reddy KS, Ushasree P, Kumar SD, Goud SA. Prednisolone induced Iatrogenic Cushing's Syndrome associated with secondary diabetes: A case report. *J Basic Clin Pharma.* 2018;9:111-2.
8. Li YR, Tsai CY, Hseuh C, Lin CW, Chen ST, Lin JD, et al. A young adult woman with severe osteoporosis due to Cushing's disease: A case report and literature review. *JIMT.* 2016;27(5):267-73.
9. Sharma TS, Neiman KL, Feelders AR. Cushing syndrome: epidemiology and developments in disease management. *Clin Epidemiol.* 2015;7:281-93.
10. Aljebin YJ, Rashed AAB, Alahmed MA, Alsamadani JH, Mahamat FMA, Alrsheedi ASE, et al. Literature Review: The Efficacy of Glucocorticoids in IgA Nephropathy Patients. *Entomol Appl Sci Lett.* 2021;8(2):85-90. doi:10.51847/mSqq8ILxvW
11. Krasniqi M, Nallbani G. The effect of corticosteroids on macular edema in patients with noninfective uveitis. *J Adv Pharm Educ Res.* 2022;12(2):19-22. doi:10.51847/TyXpedbBsI
12. Rafiq N, Nabi T, Dar SA, Rasool S. Presentation and outcome of patients with an adrenal mass: A retrospective observational study. *Clin Cancer Investig J.* 2020;9(5):198-204.